1 / 8

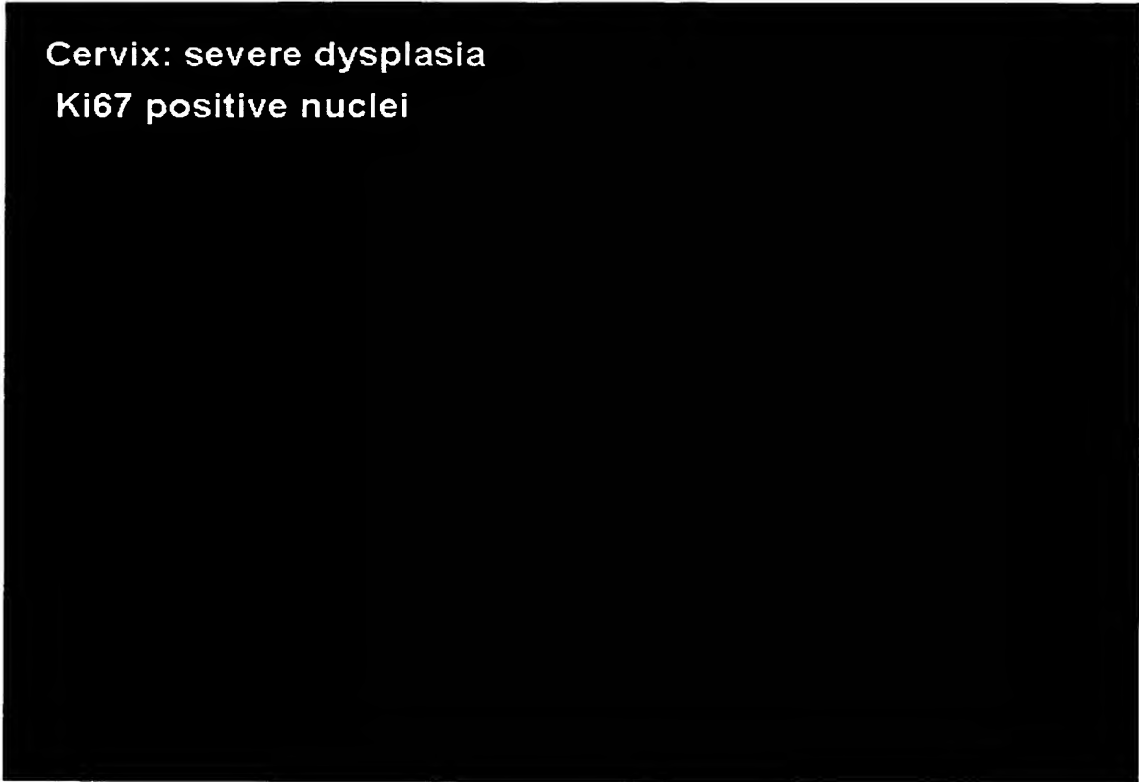
Fig. 1



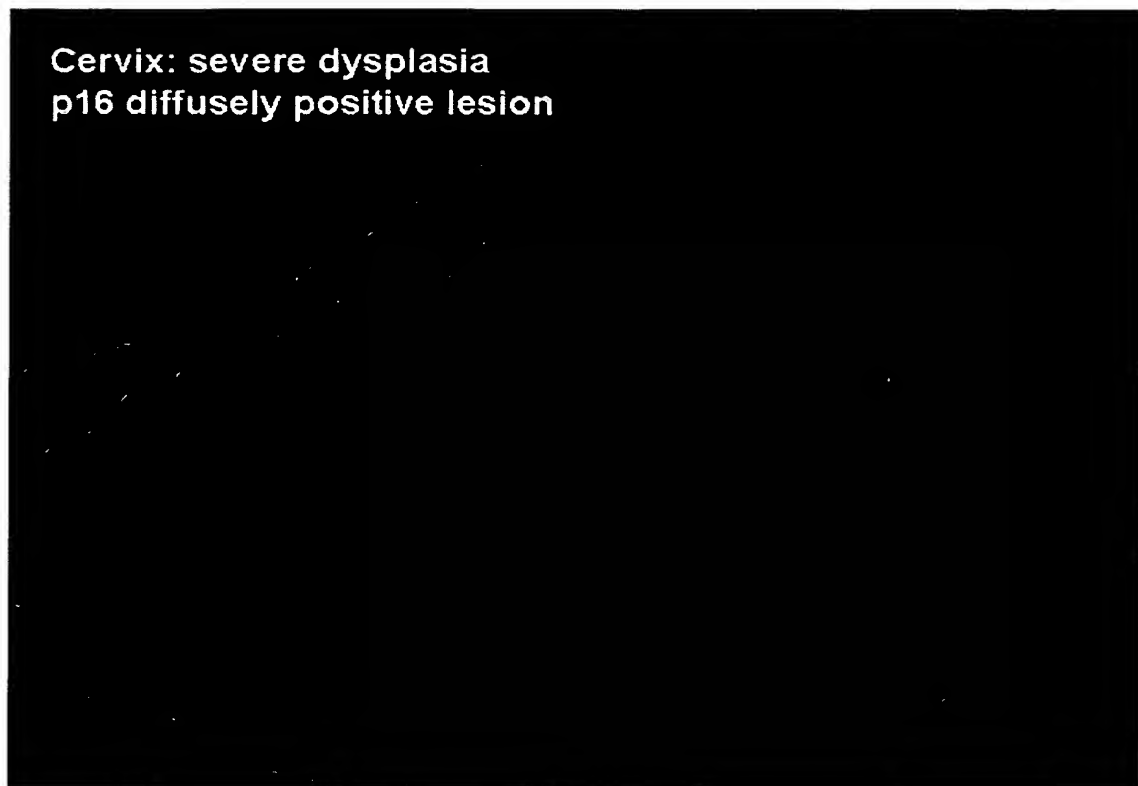

2/8

Fig. 2

Cervix: severe dysplasia
Ki67 positive nuclei



3/8

Fig. 3



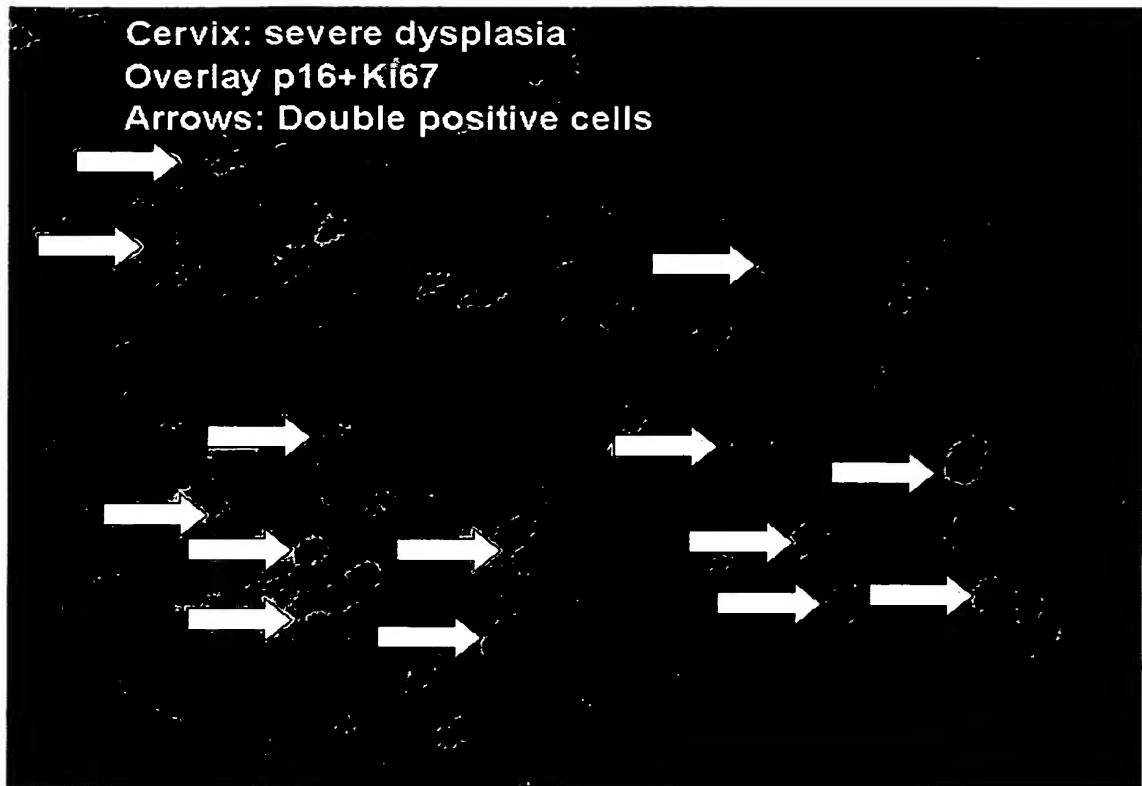

4 / 8

Fig. 4



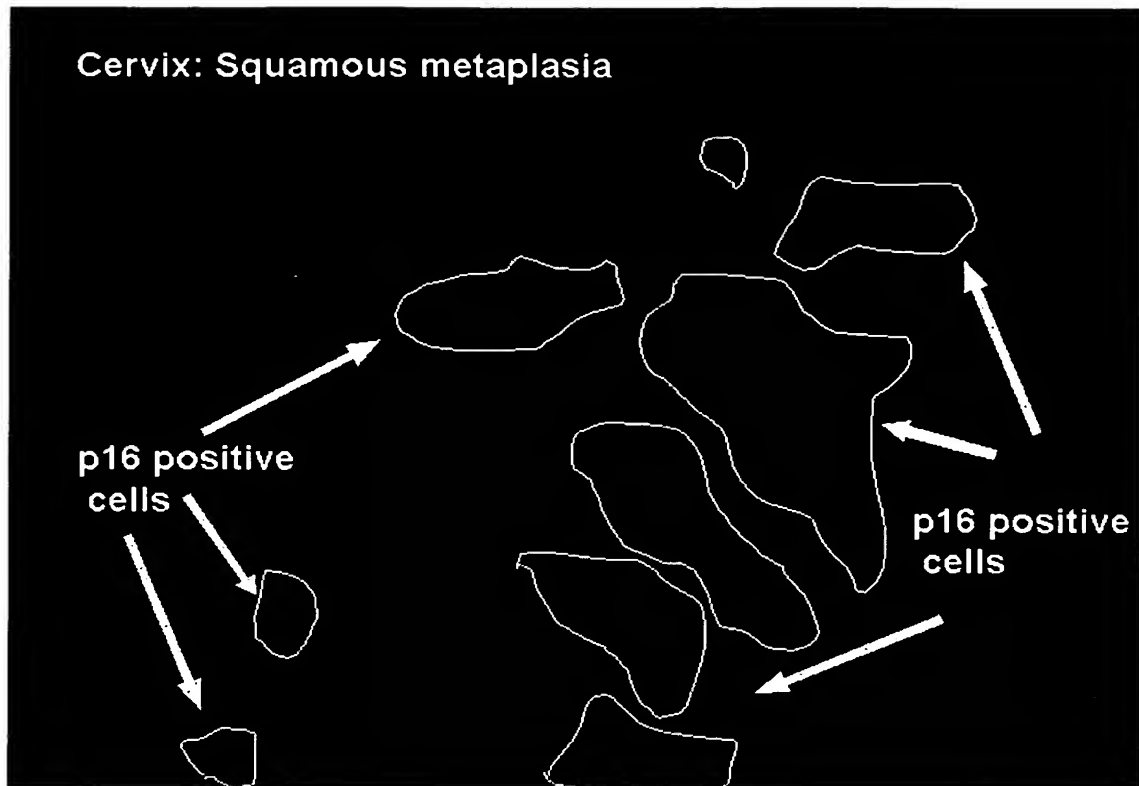

5/8

Fig. 5



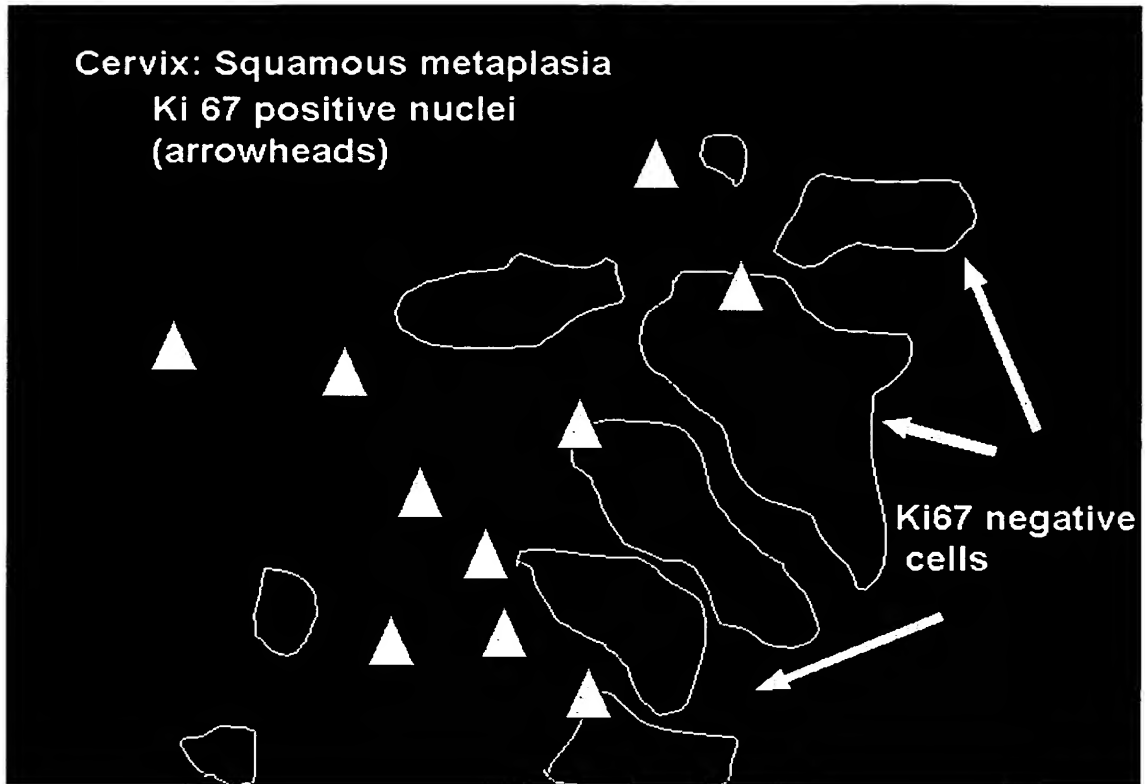

6/8

Fig. 6



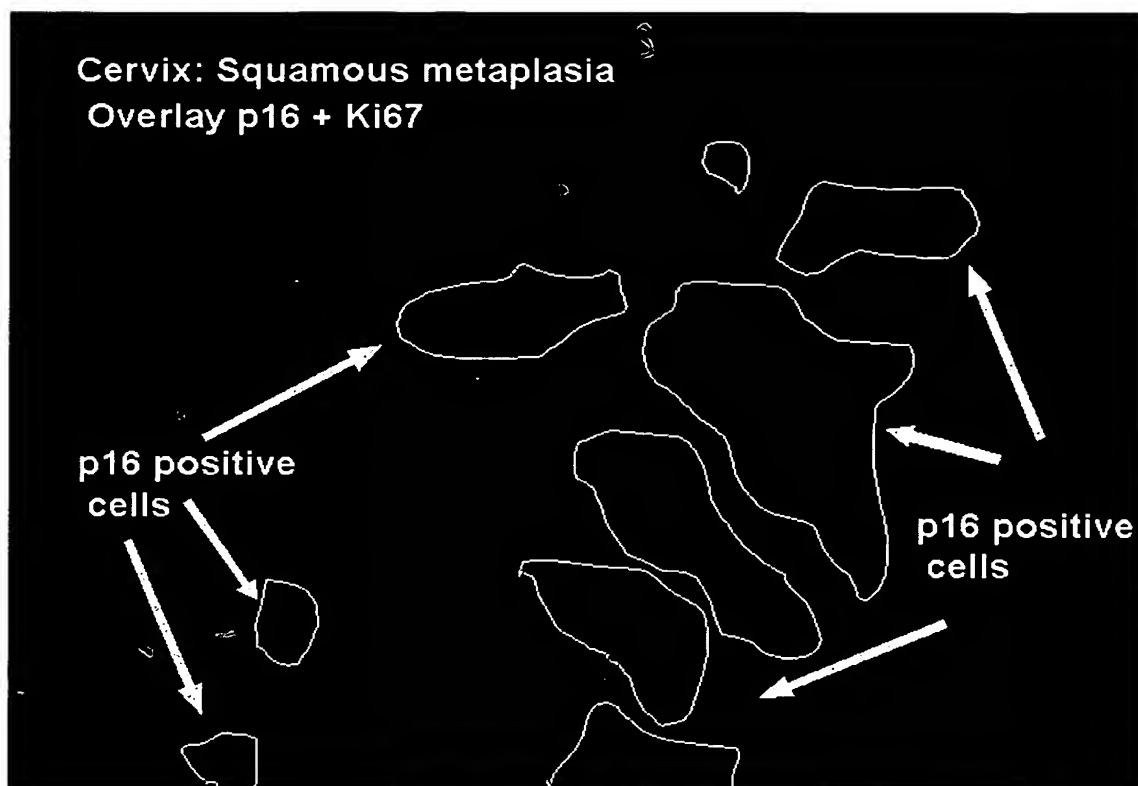

7/8

Fig. 7



8/8

Fig. 8

